

Name : shahd Nashwan Muhammed Mahmuud

Gender :female

Age :19 years old

On Thirteen December 2016 i was oncall East Erbil emergency hospital ,i received this girl whom severely injured by blast explosion in mousil city with multiple shrapnels in her body (hands , neck, chest and face).

Most of the shrapnels was within the face .

The patient also had fracture and avulsed part of the left side of zygomatic bone and overlying soft tissue and floor of the orbit which contain shrapnels and foreign bodies and laceration and loss of eyelid.

The right side of the eye was ruptured due to multiple foreign and shrapnels inside right eye and laceration and loss of eyelid.

The mandible was severely fractured in bilateral of symphyseal and angle of mandible left



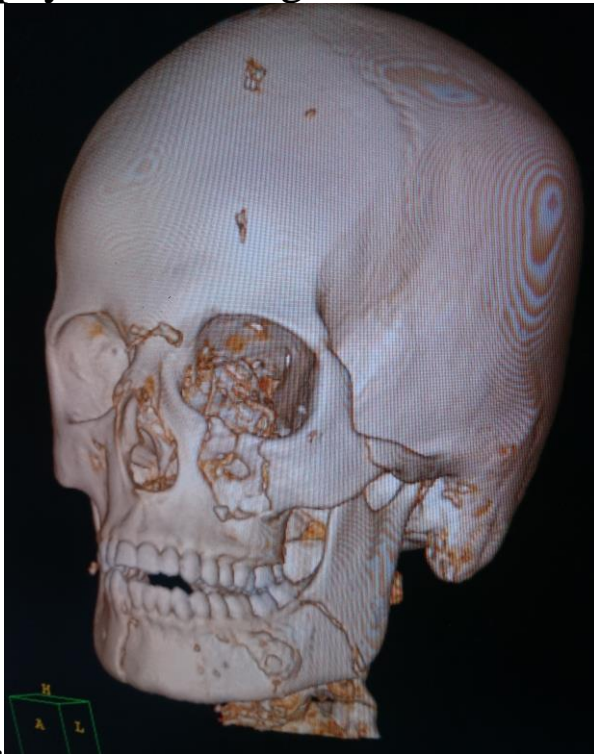

side.

3D of CT SCAN



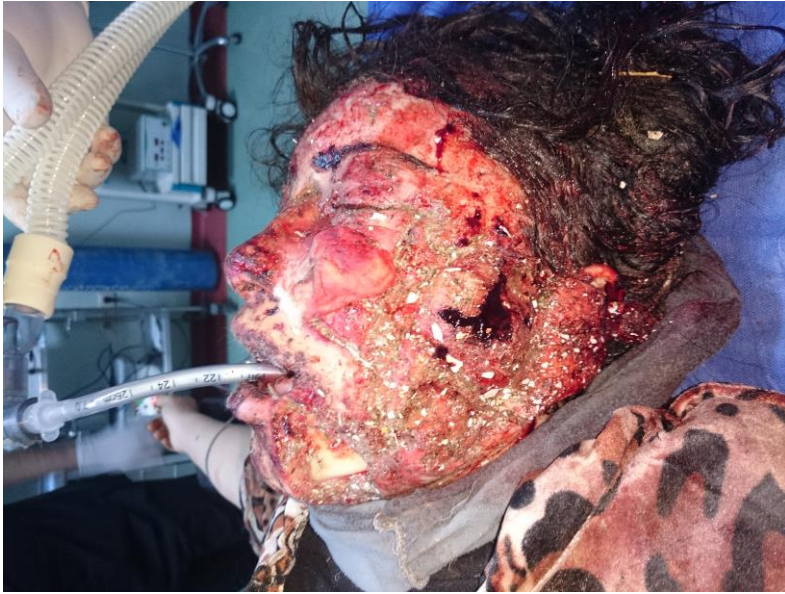

Before operation



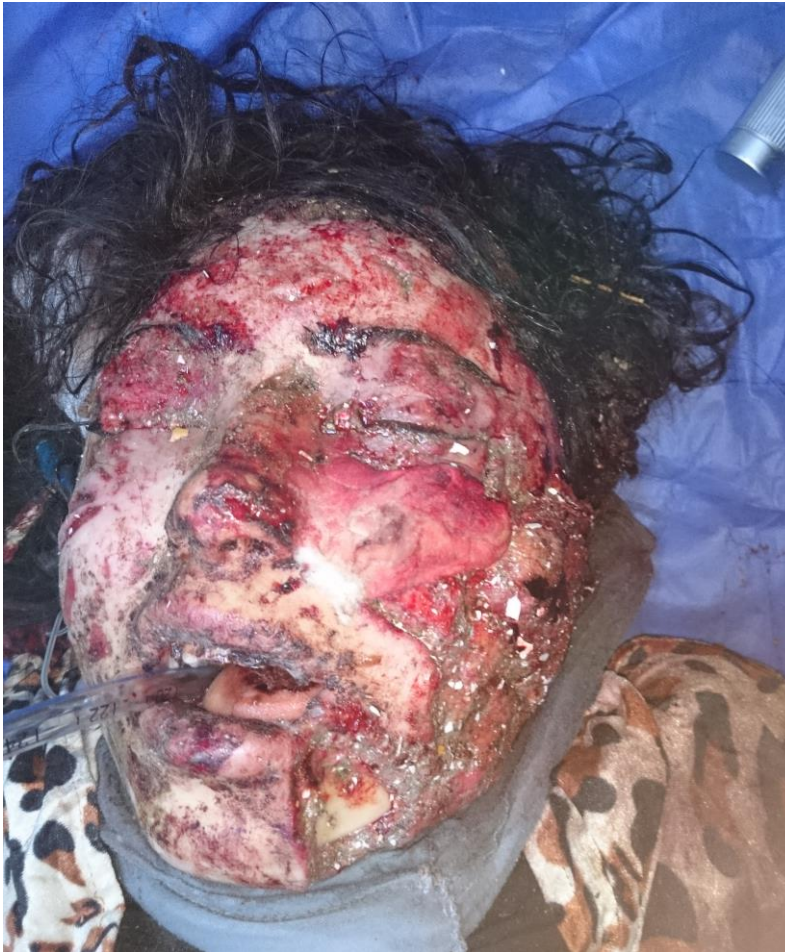

Before operation

Treatment plan:

Thorough washing using normal saline and brush to remove most of the foreign bodies inside the wound. The ruptured eyeball sutured by ophthalmologist and we excised necrotic tissue and suturing in multilayer but their was soft tissue defect over the zygoma and used arch bar and wire for intermaxillary fixation to treat fracture mandible.



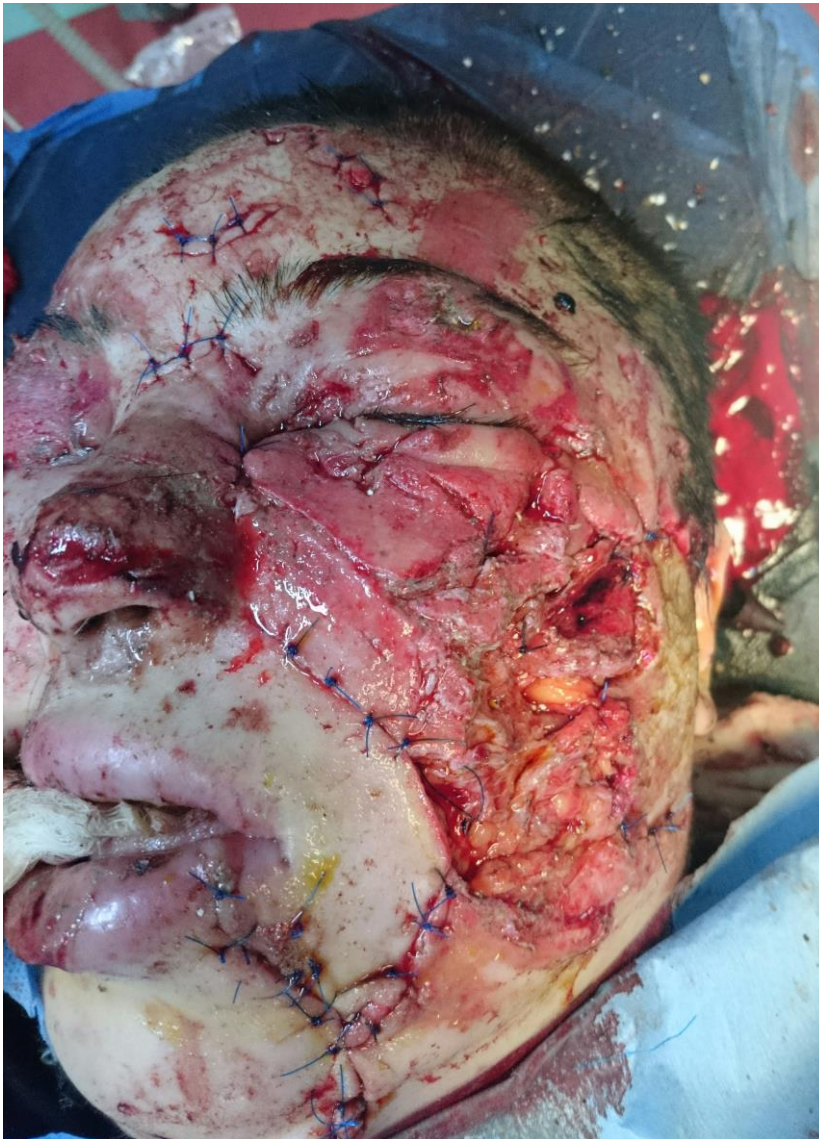

Afer operation



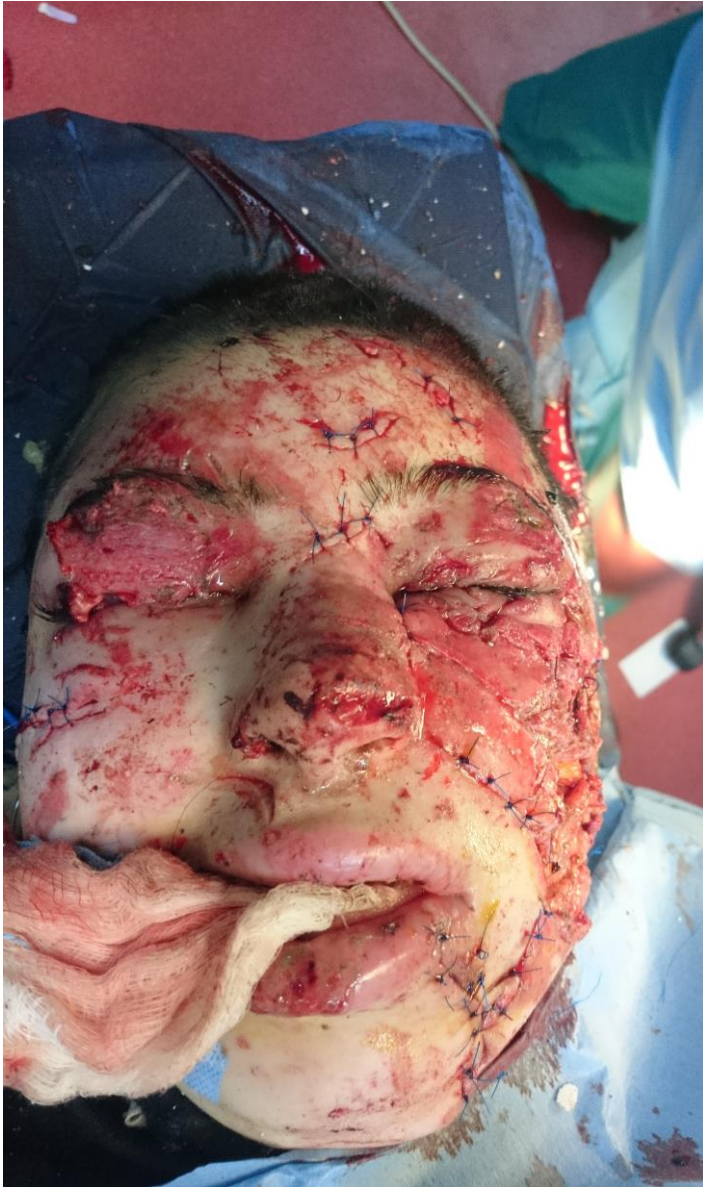

After operation

After four days she had two intensive surgeries of her eyes. The right eye has no movement and light perception and the left eye has little movement and light perception.



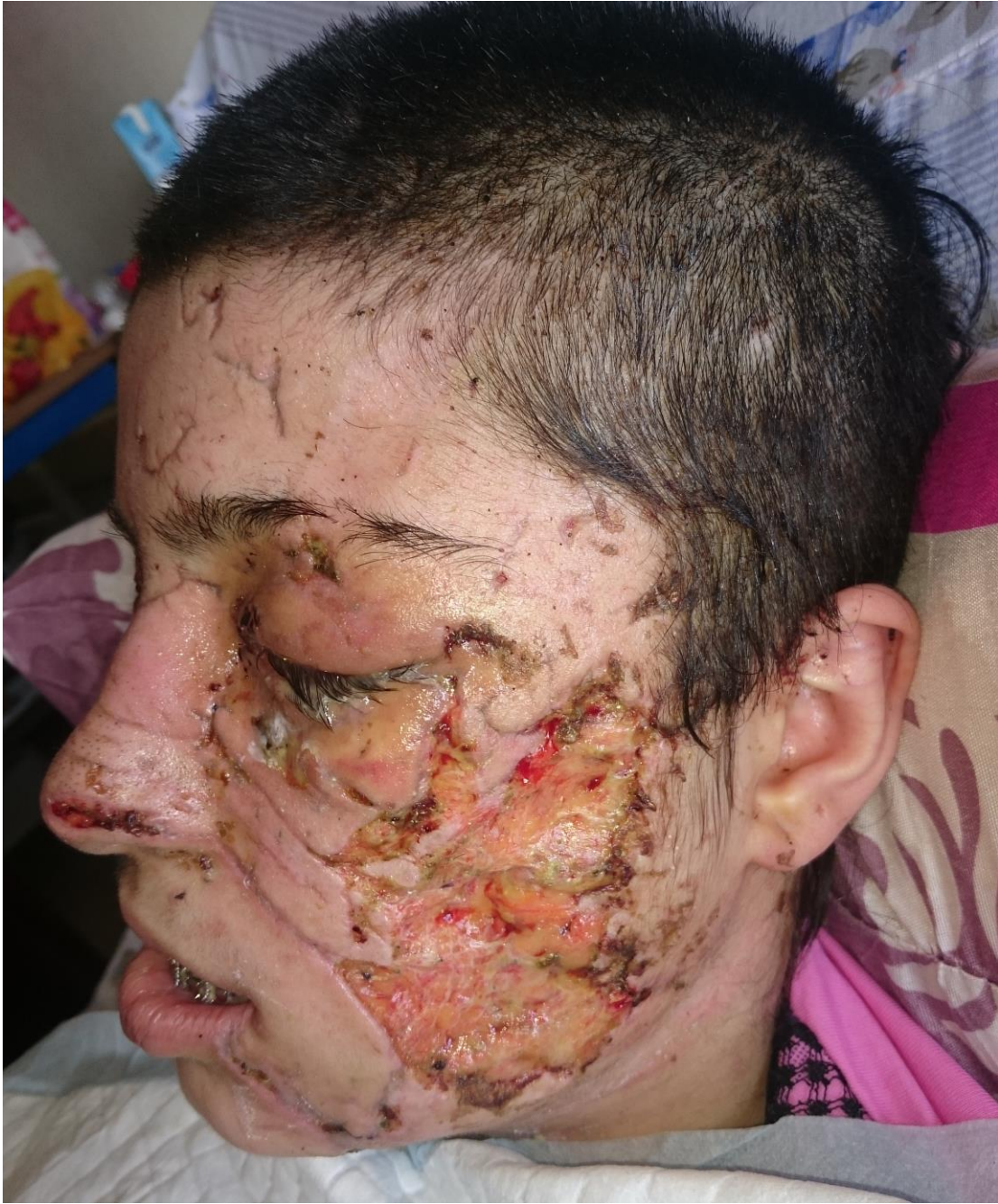

After fourteen days



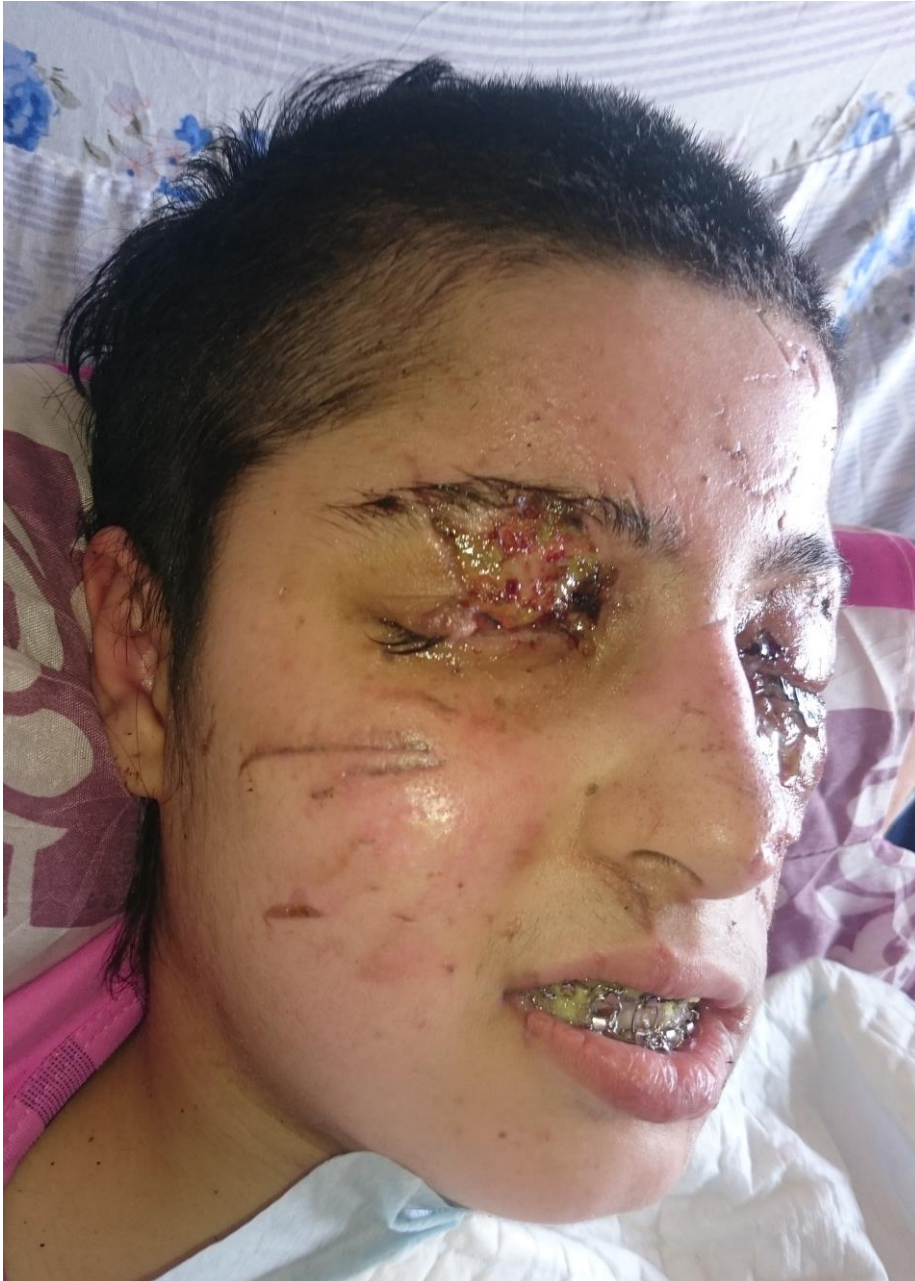

After fourteen days

The operation done by karzan ikram ahmed (max facs practitional ,oral surgeon and second year candidate of Kudistan board of medical specialty in max facs) and supervised by assistant proff. Dr othman abubakr omer.
E-mail: karzanikramahmad@gmail.com.